Areolar connective tissue (medium power)



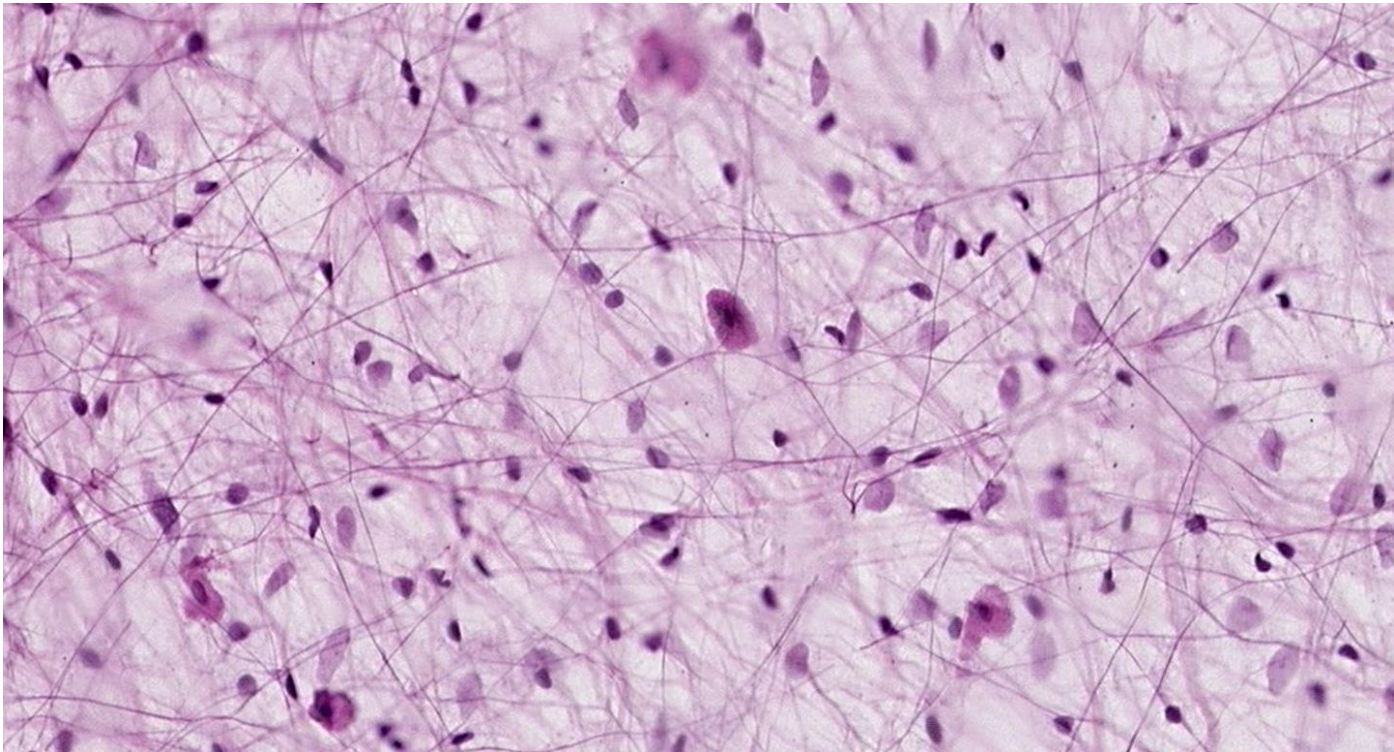

Areolar connective tissue (high power)



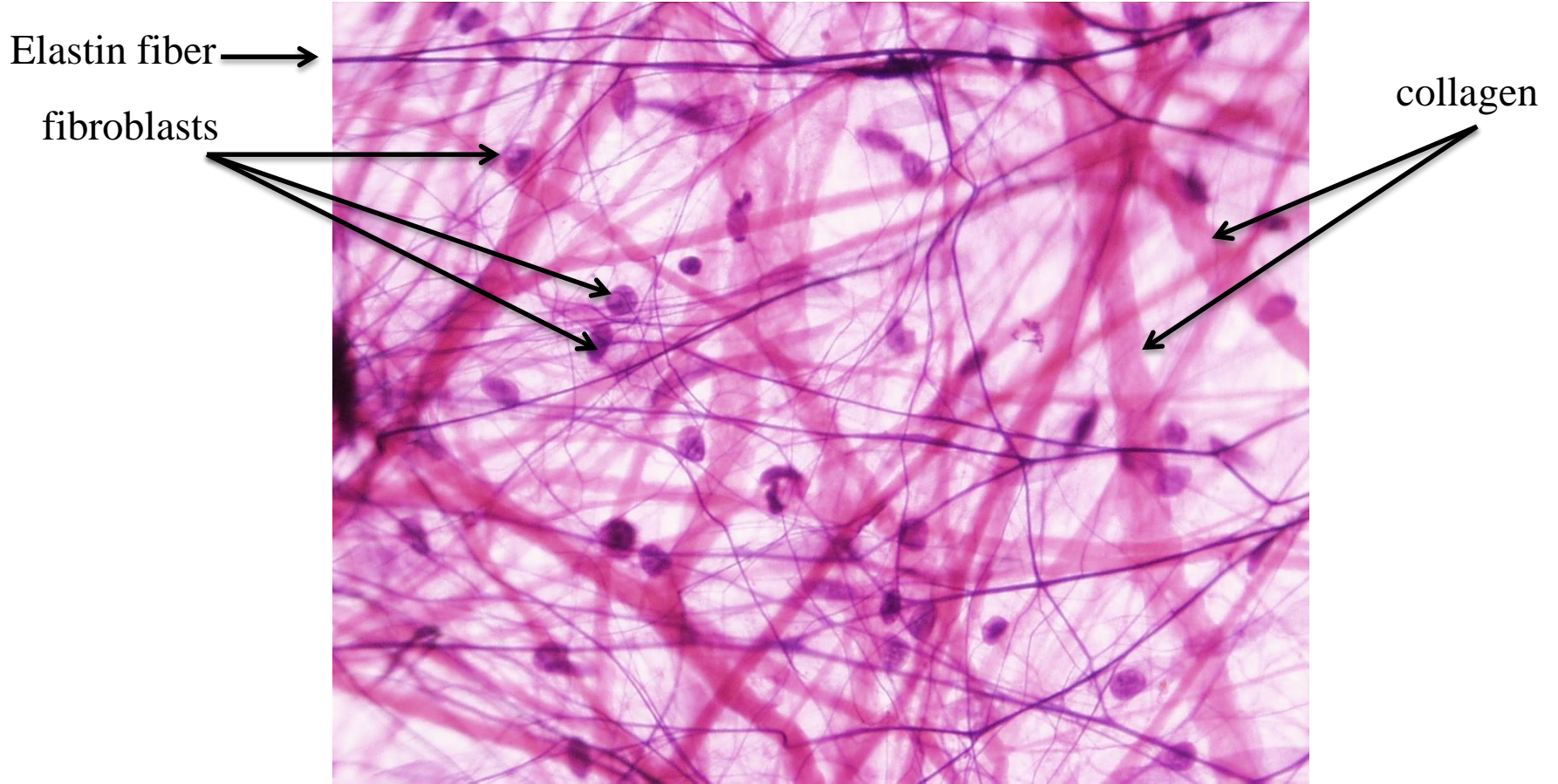

Areolar connective tissue



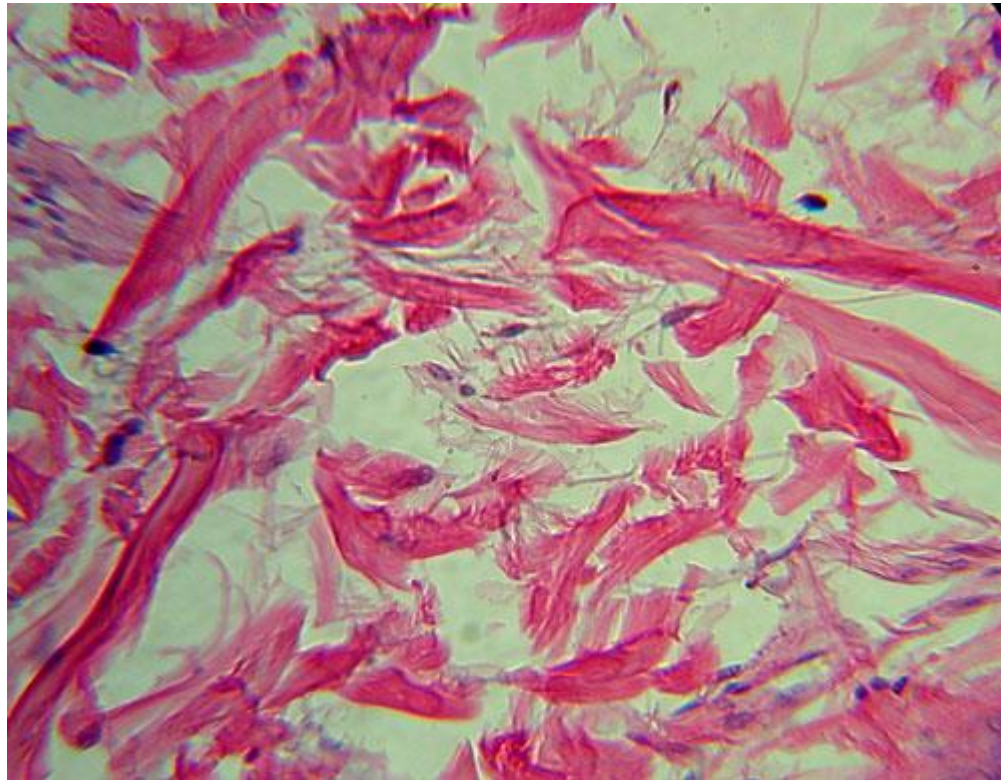

Adipose tissue



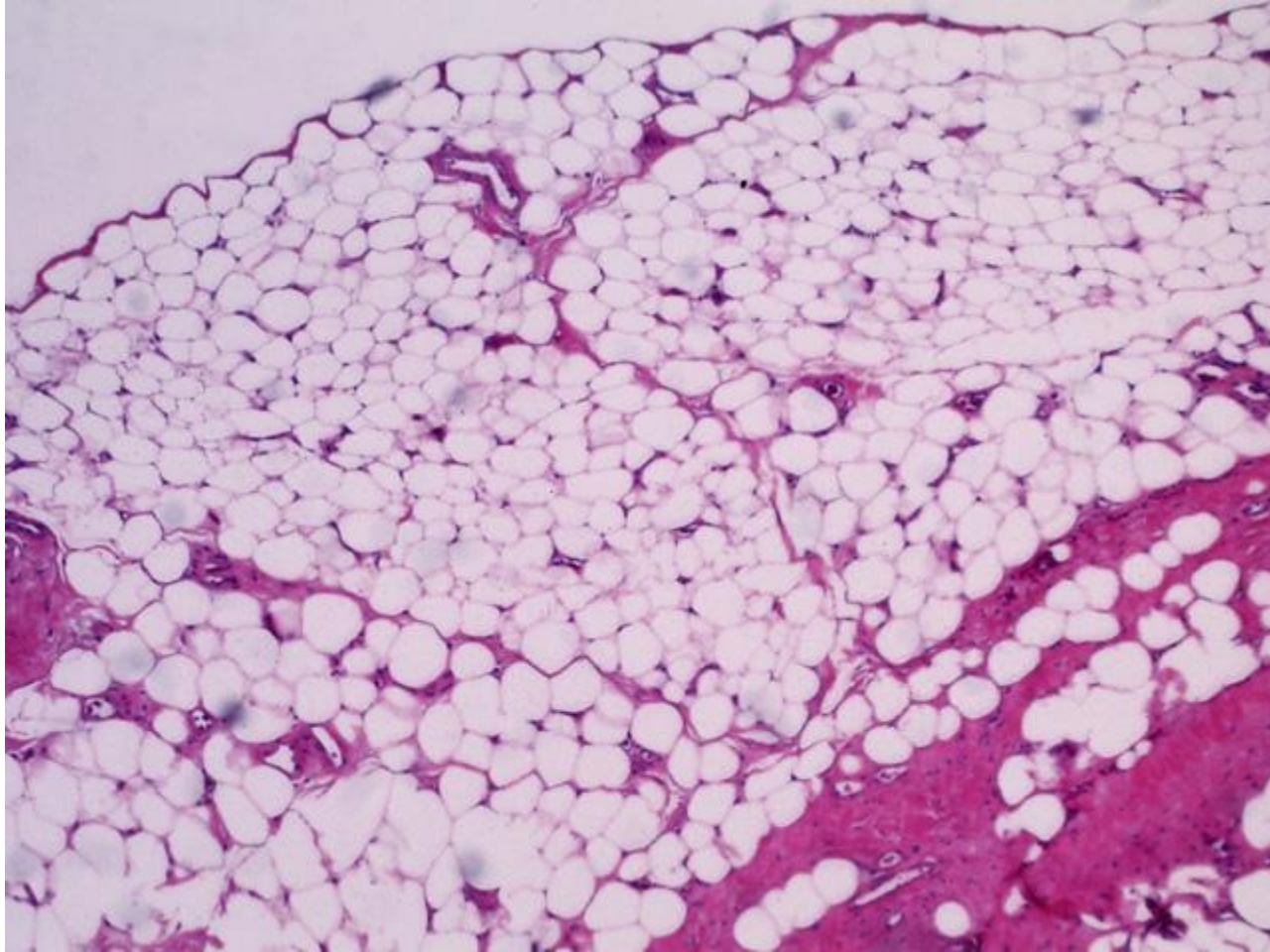

Adipose tissue



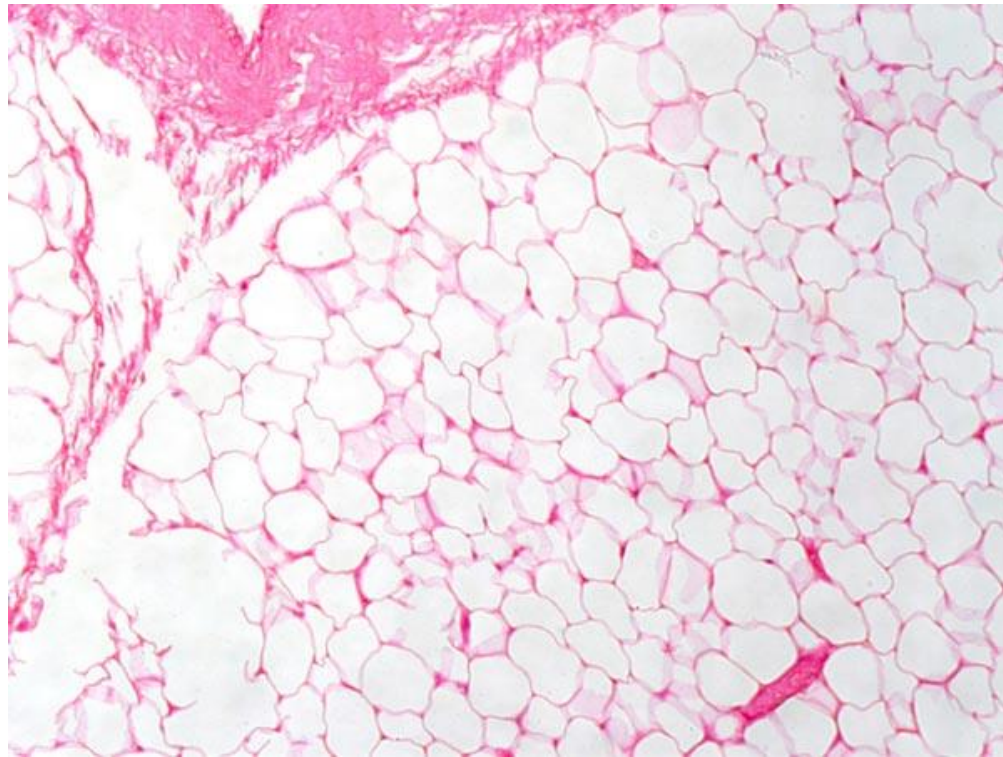

Reticular connective tissue

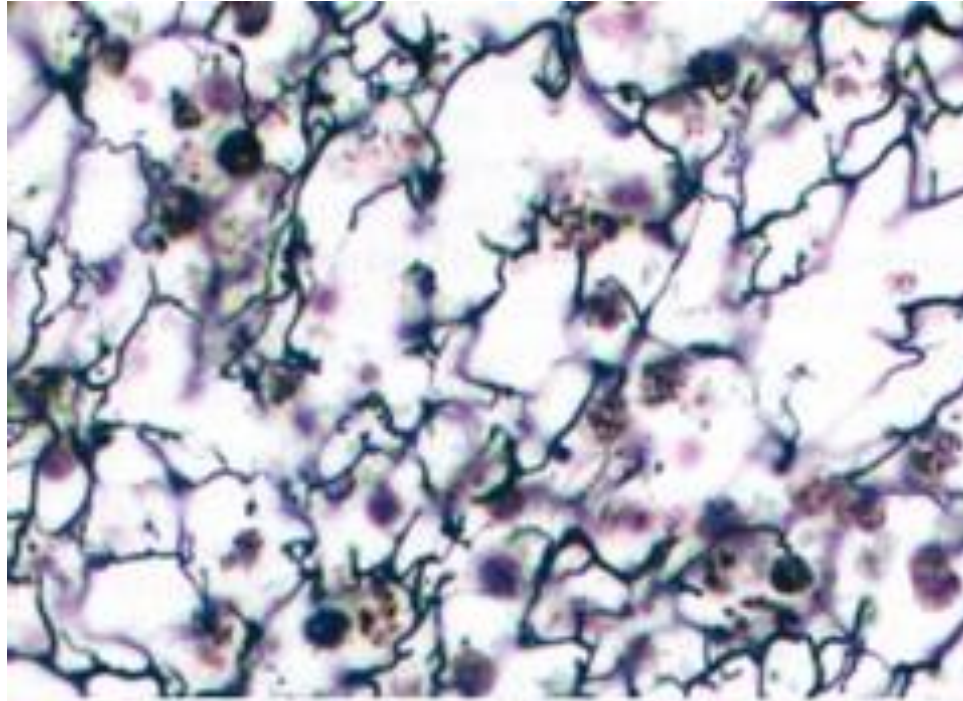

Reticular connective tissue

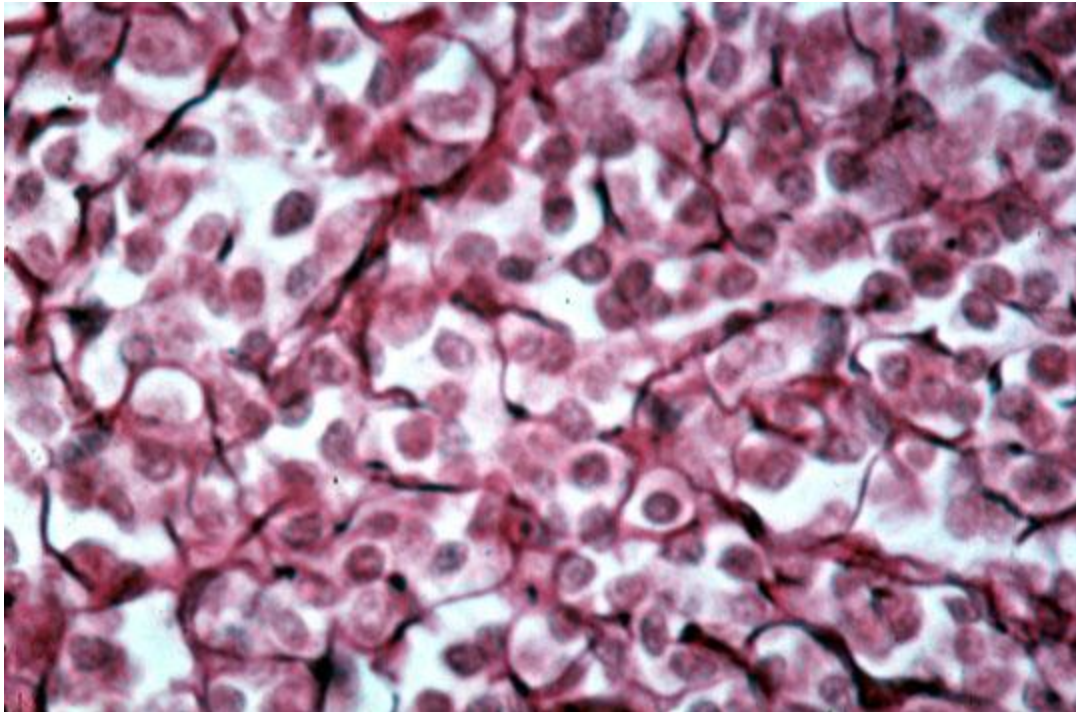

Dense irregular connective tissue

fibroblasts



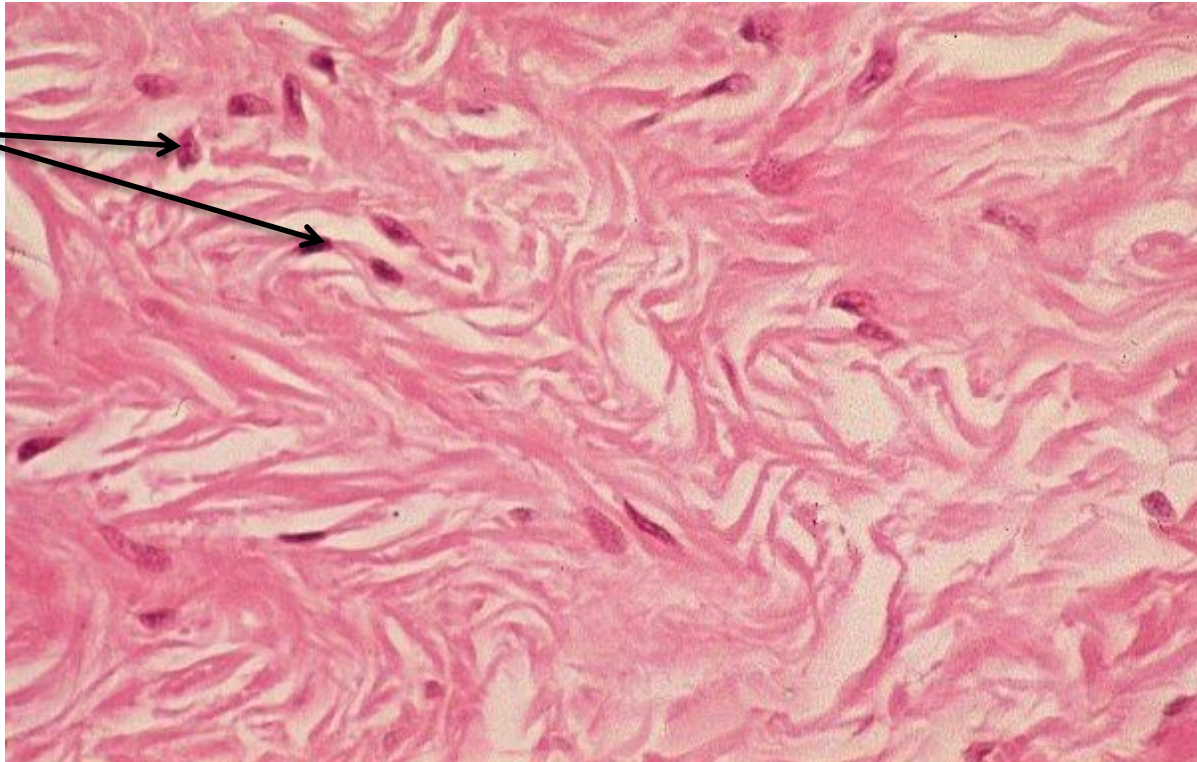

Dense regular connective tissue



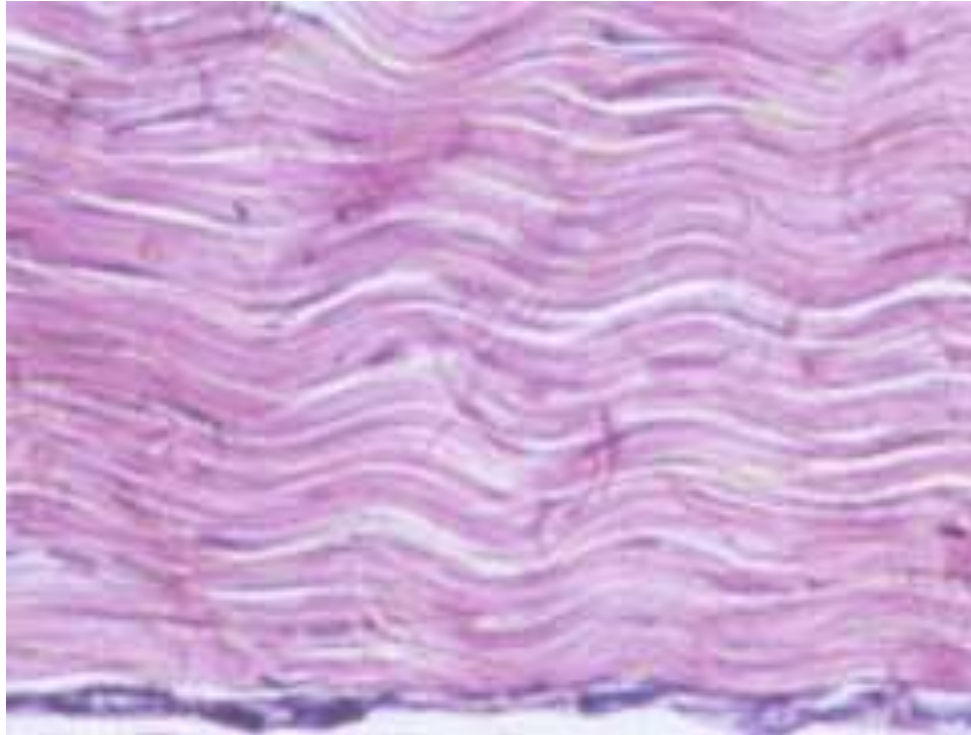

Dense regular connective tissue

