Skeletal muscle

nuclei



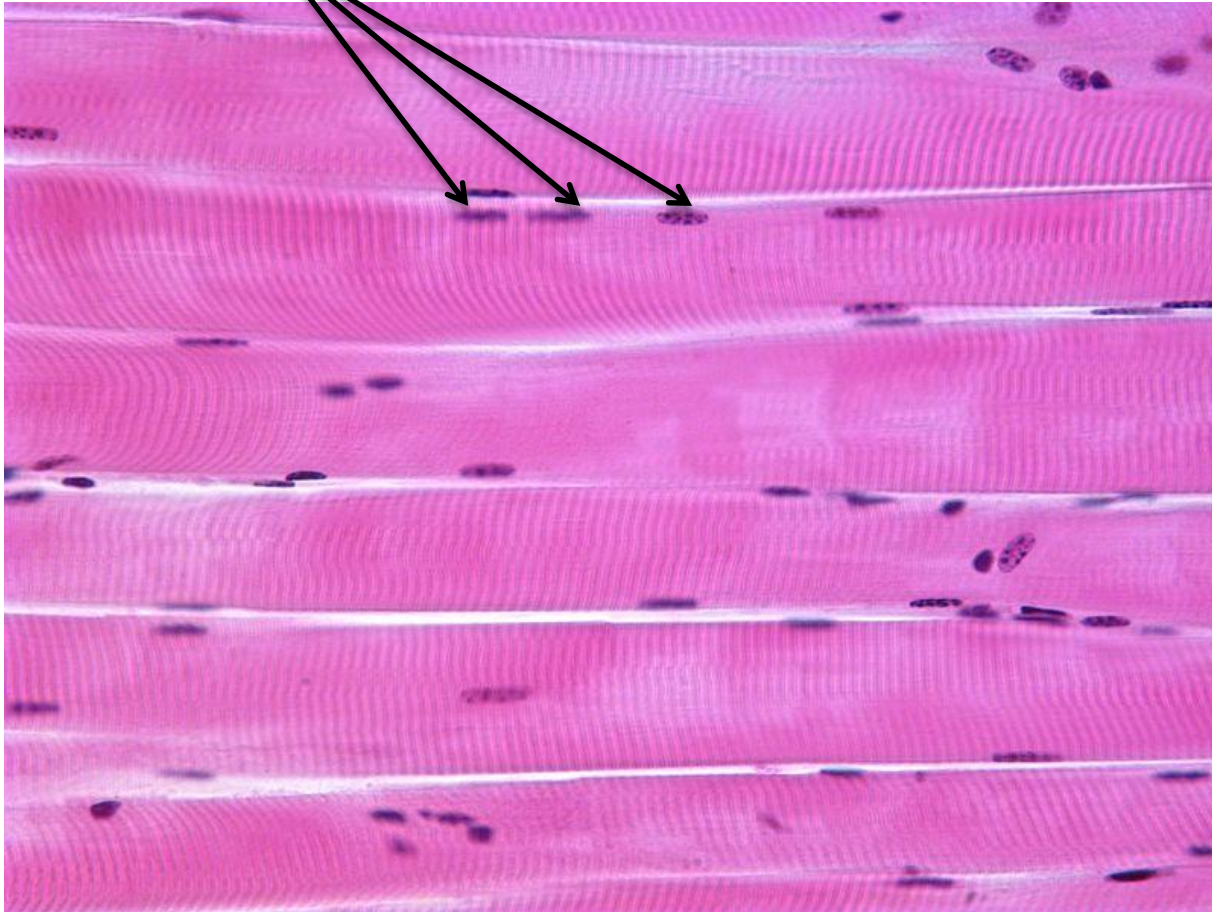

} muscle fiber

Skeletal muscle

capillary



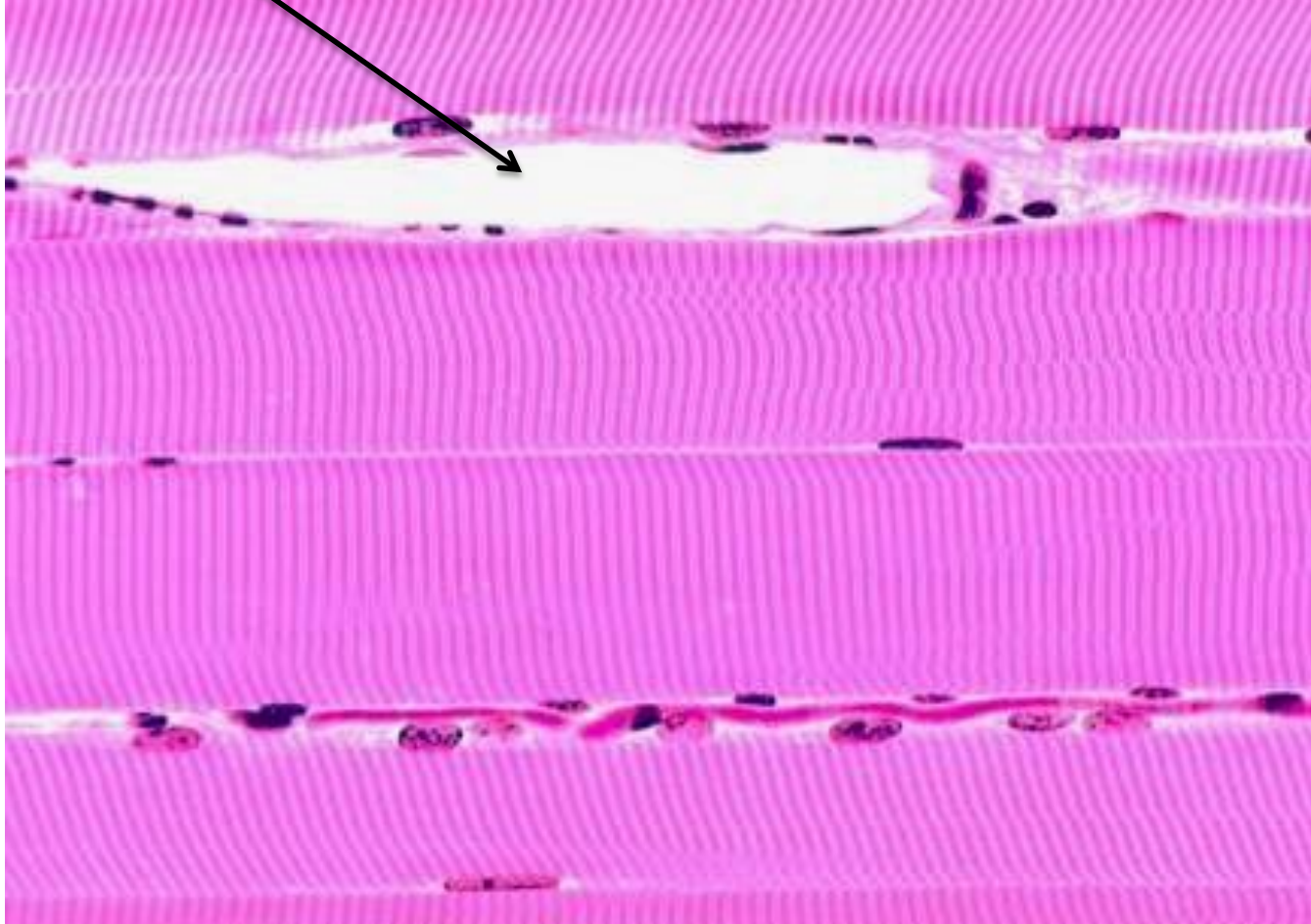

Motor unit



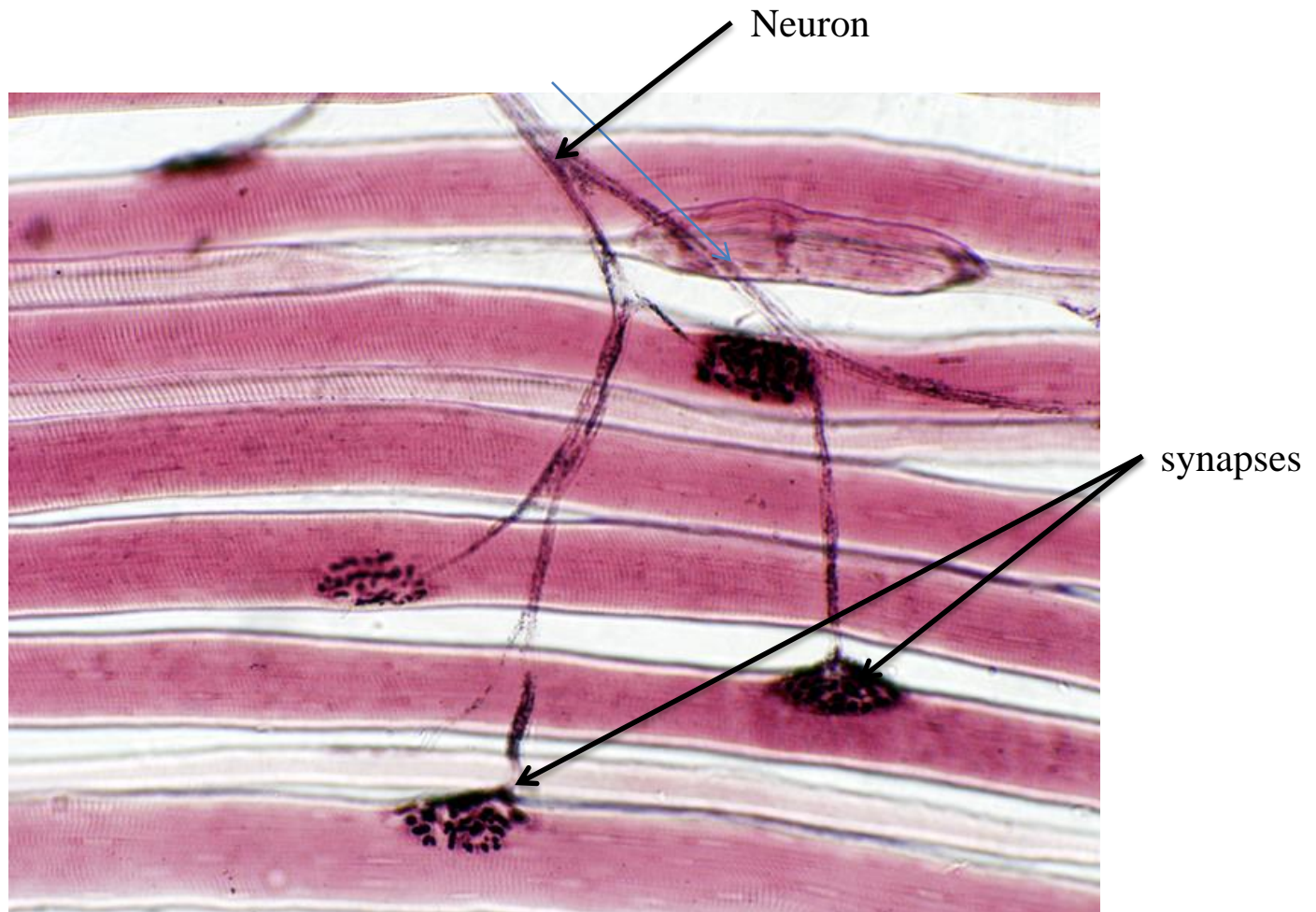

Muscle fascicle (cross-section)



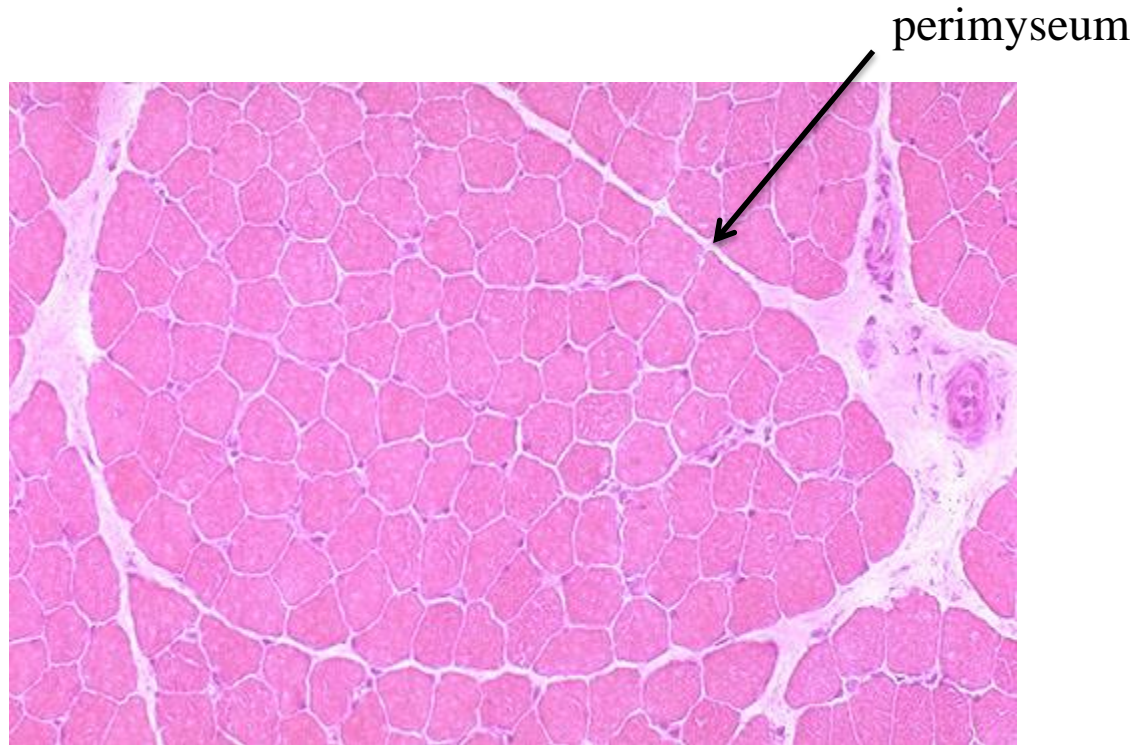

Cardiac muscle



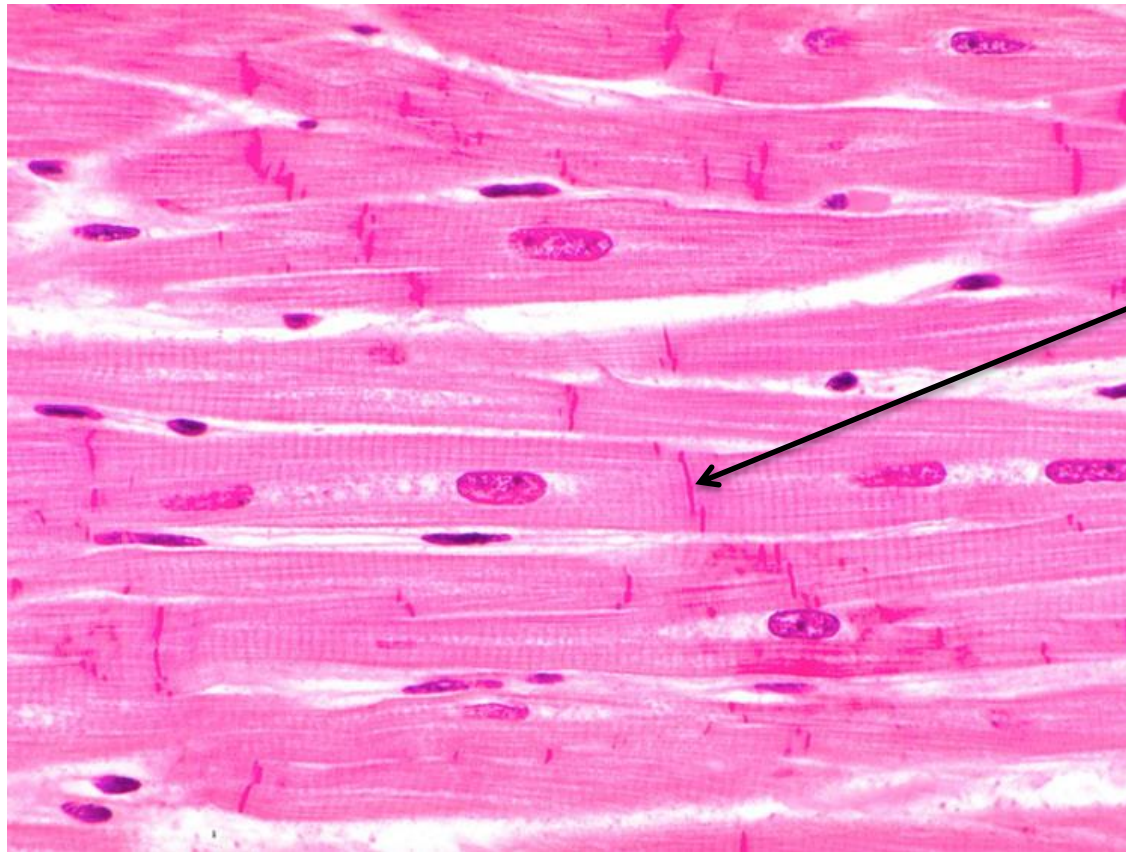

Intercalated
disc



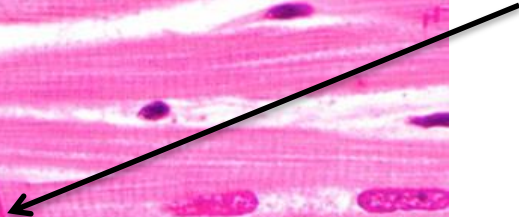

Cardiac muscle



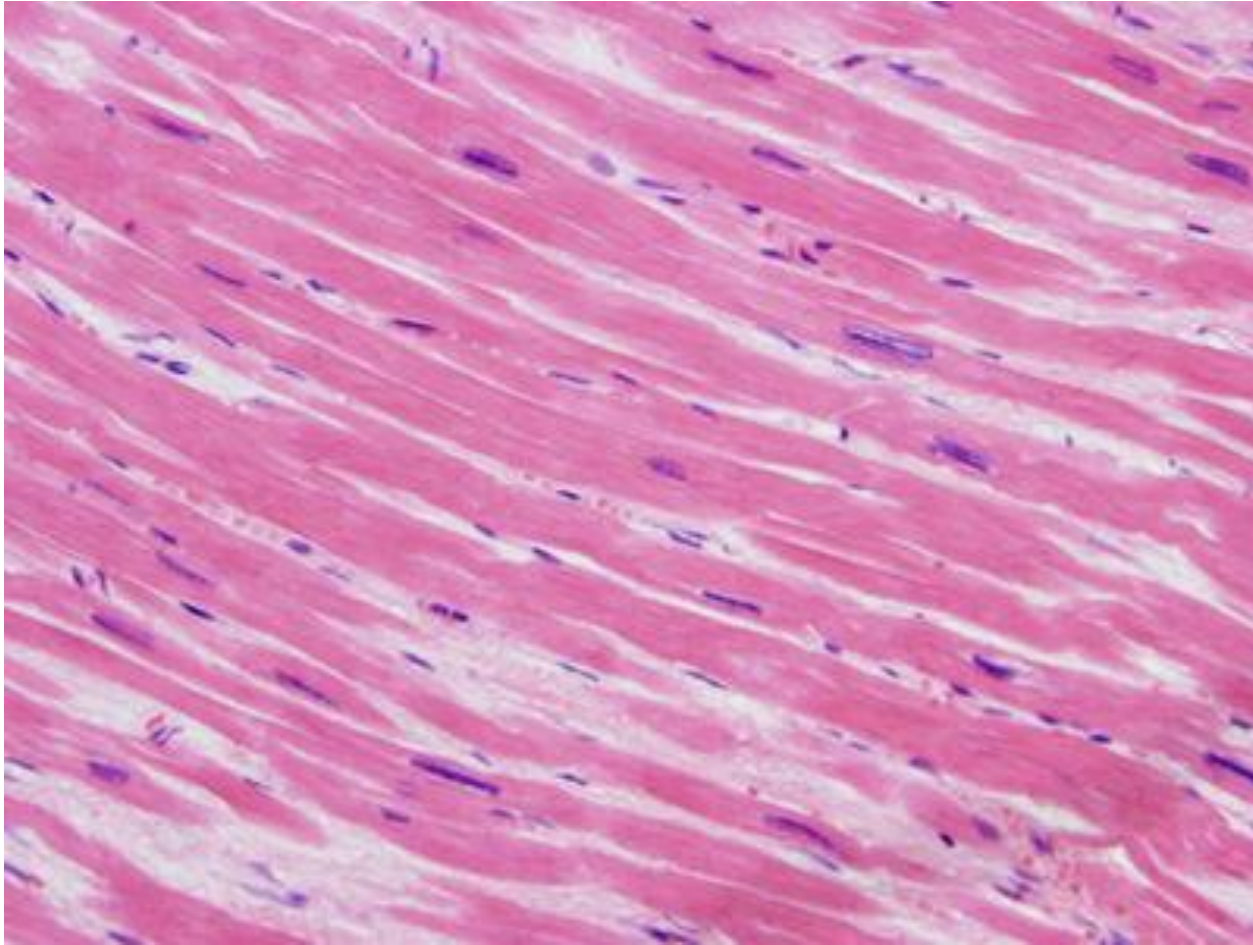

Smooth muscle



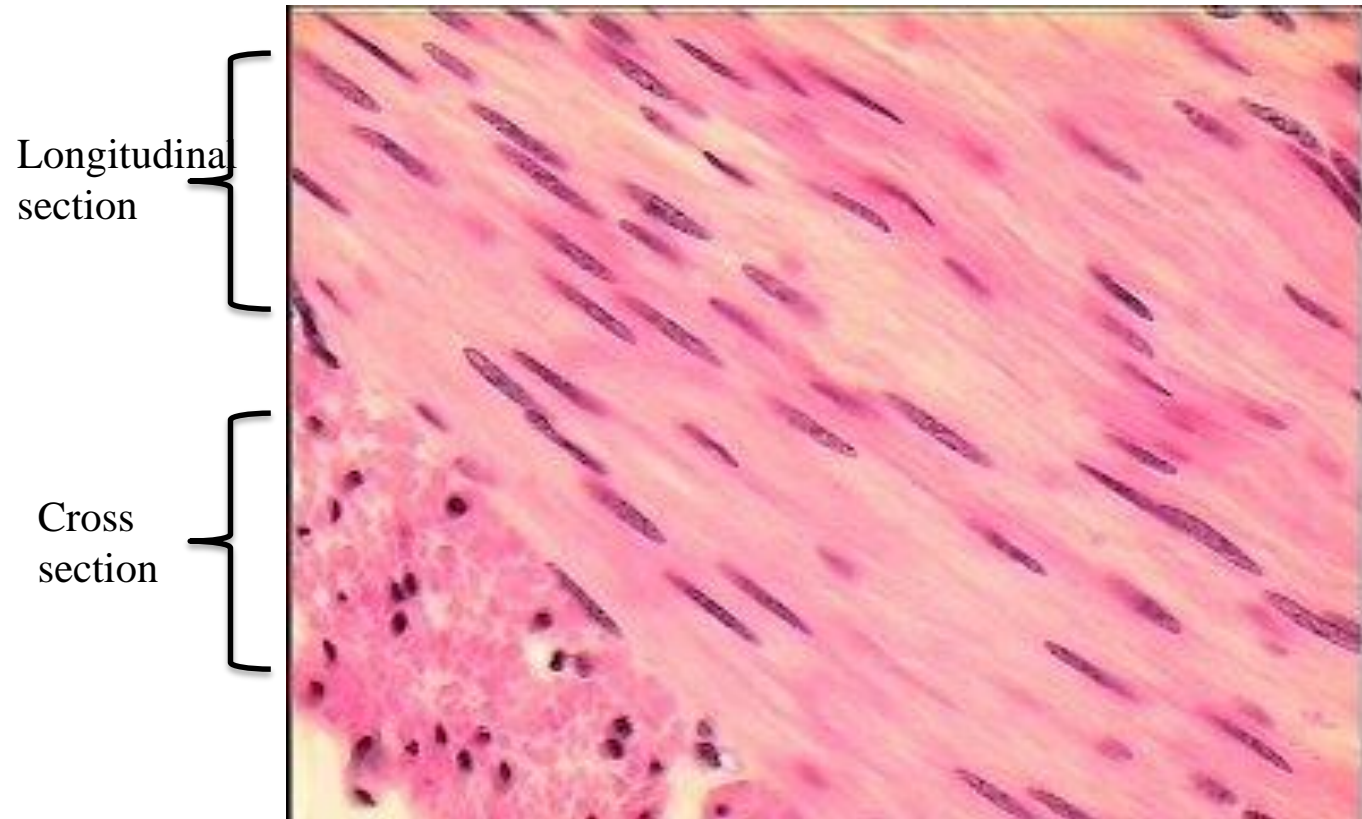

Smooth muscle

